Distal Femoral Bone Graft



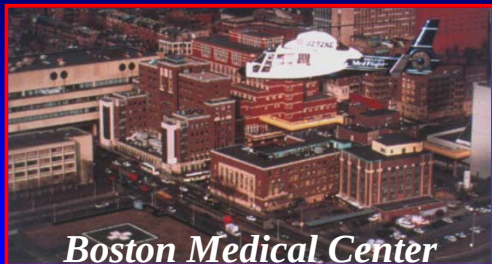

Indications

- Syndesmotic Fusion
- Lisfranc Fusion
- Nonunions with small defects (20cc)
 - ♦ Humerus
 - ♦ Ankle
 - ♦ Forearm



Instruments



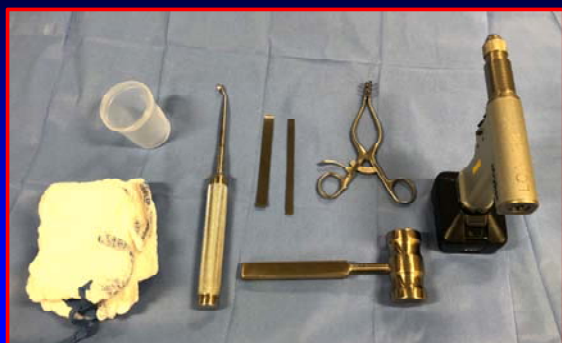

Lateral Condyle



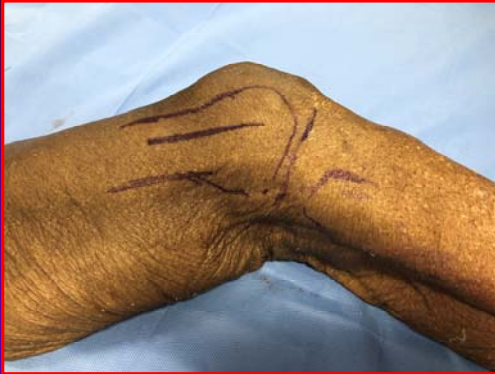

Approach



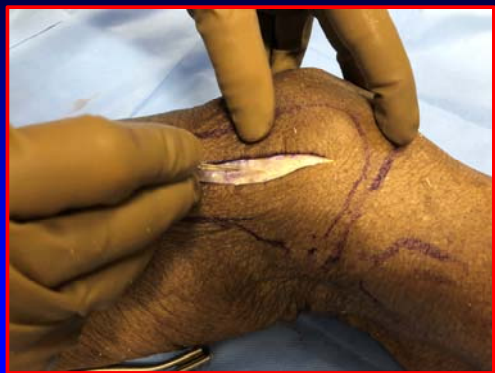

Expose ITB



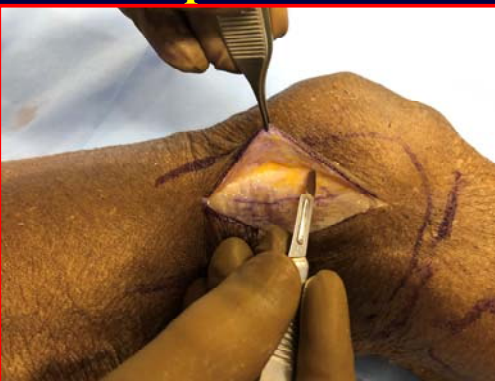

Same as a Perc Plate

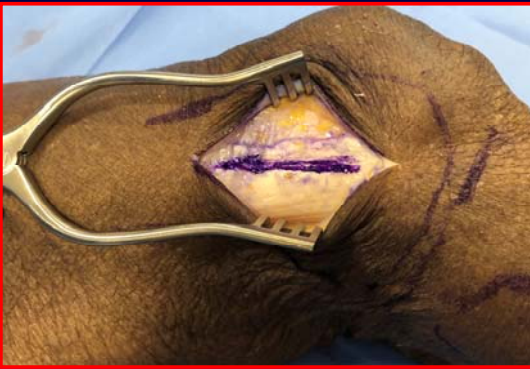

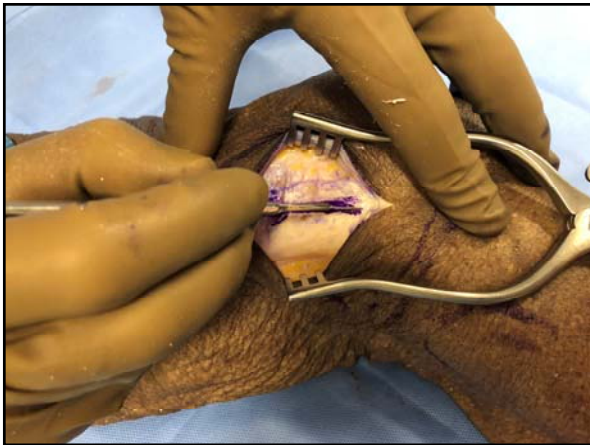

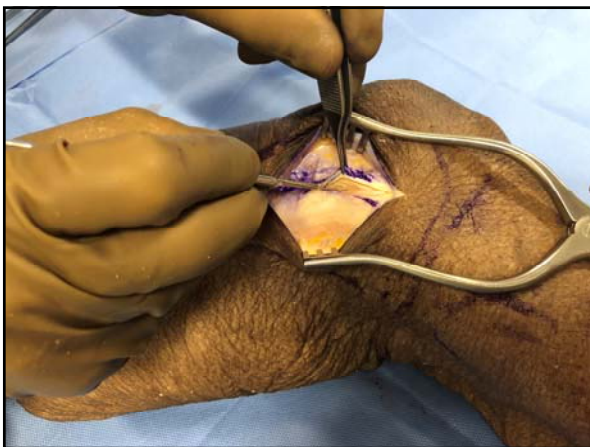

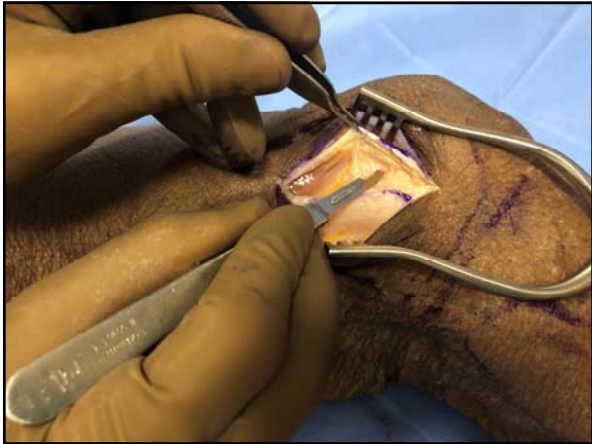

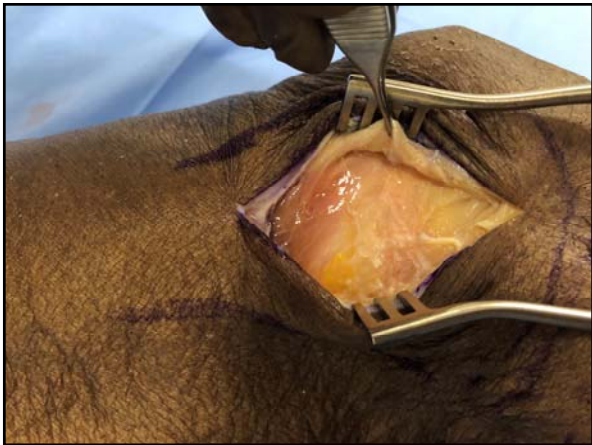

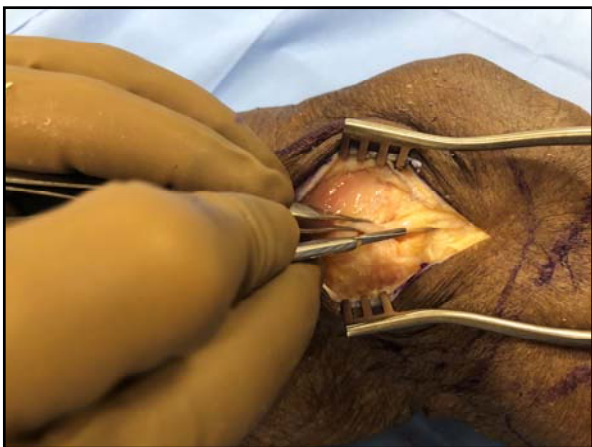

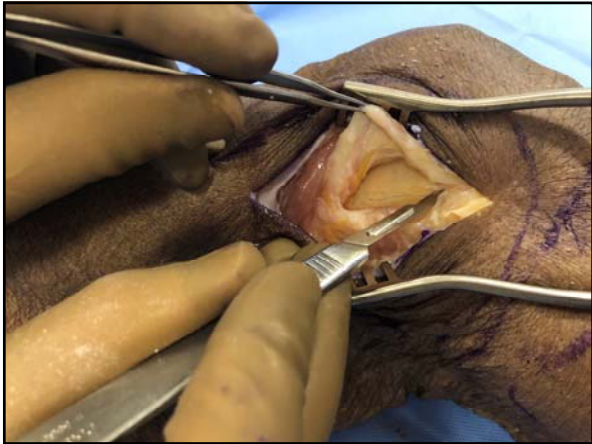

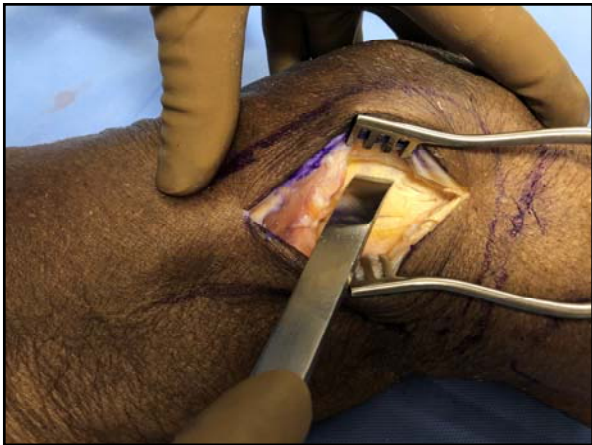

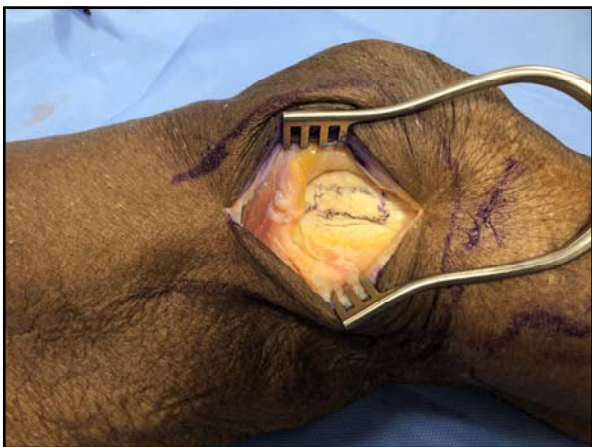

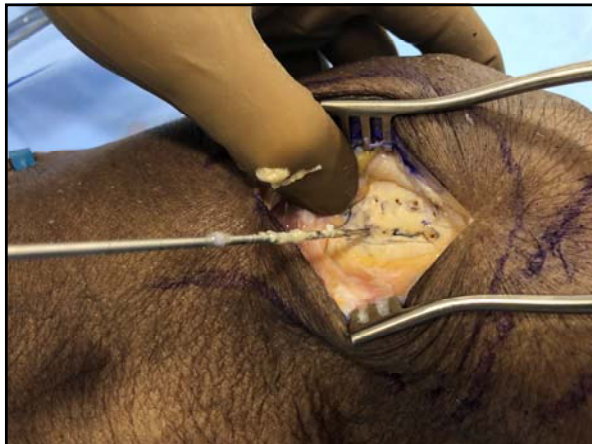

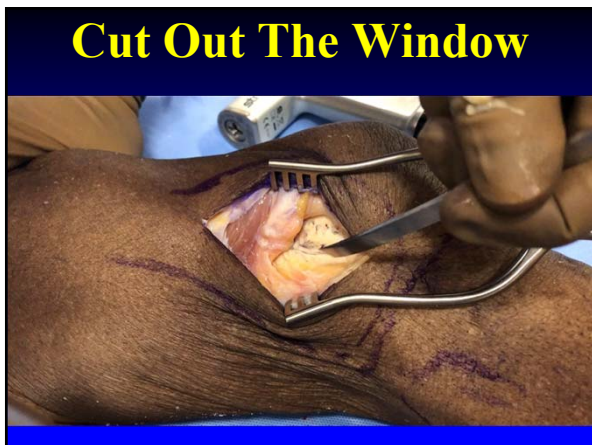

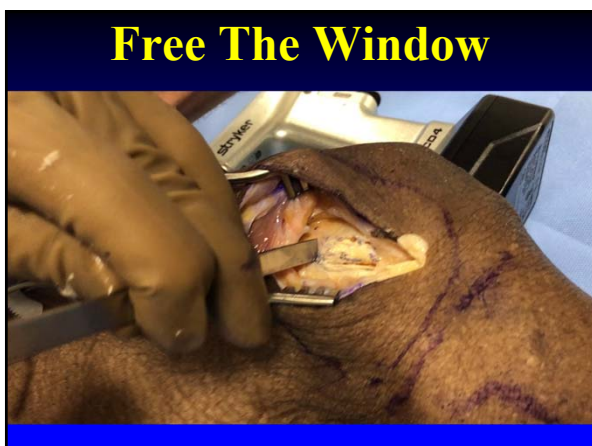

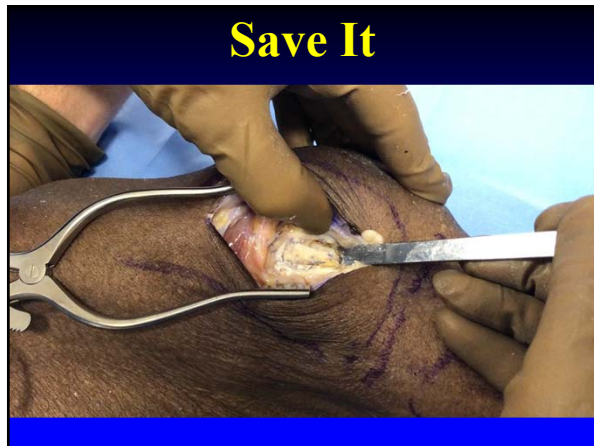

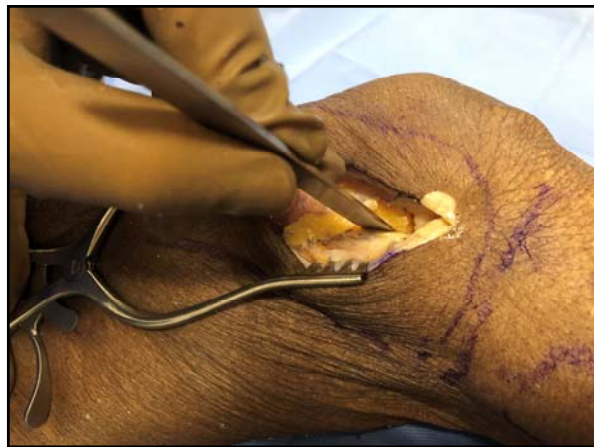

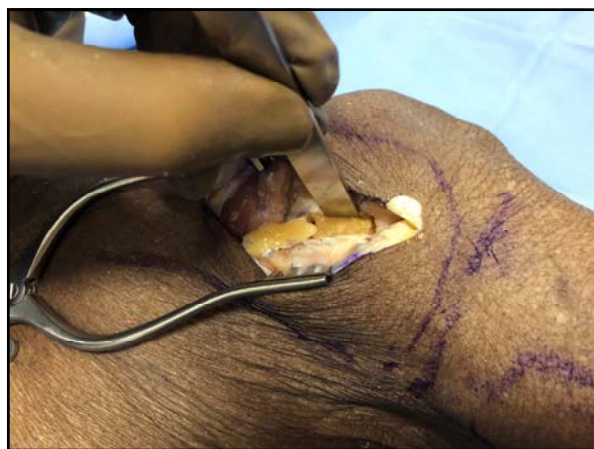

Take Out The Block



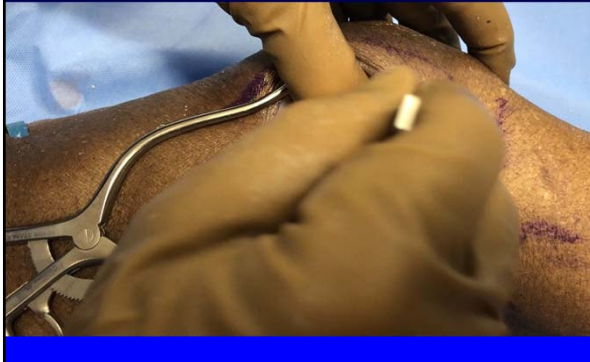

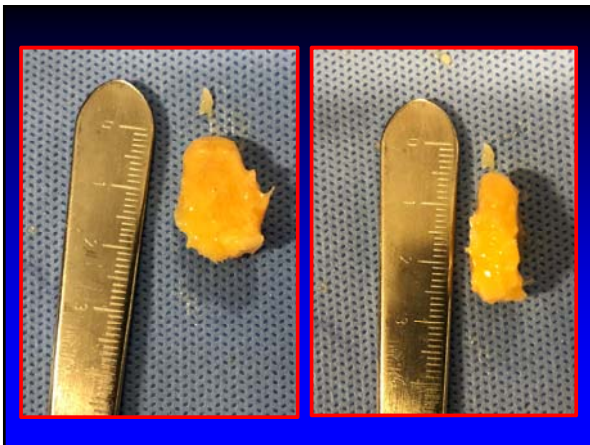

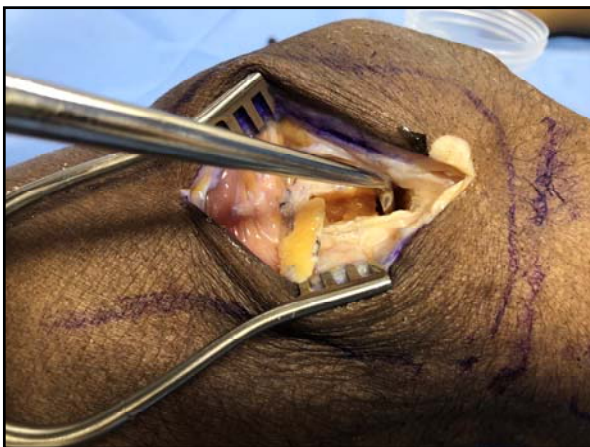

Large Currette



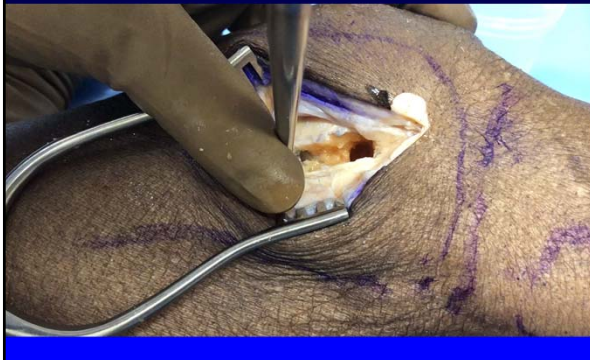

Extent of Graft

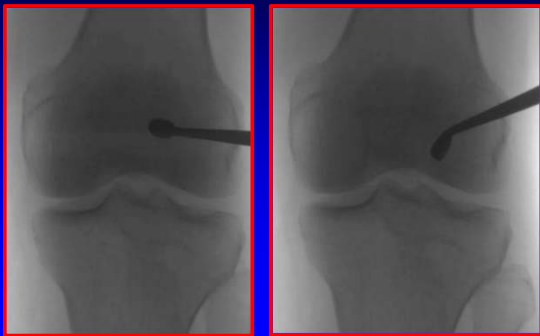

Extent of Graft



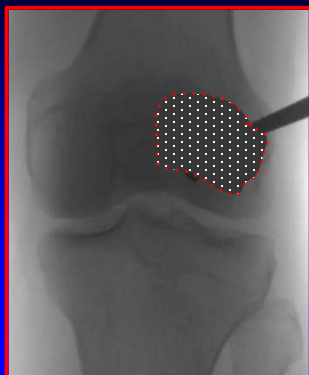

Backfill With Allograft





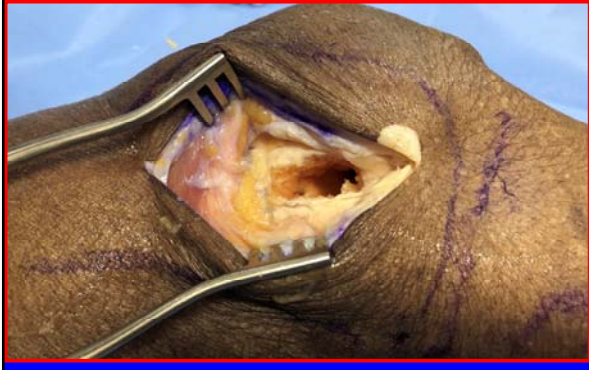

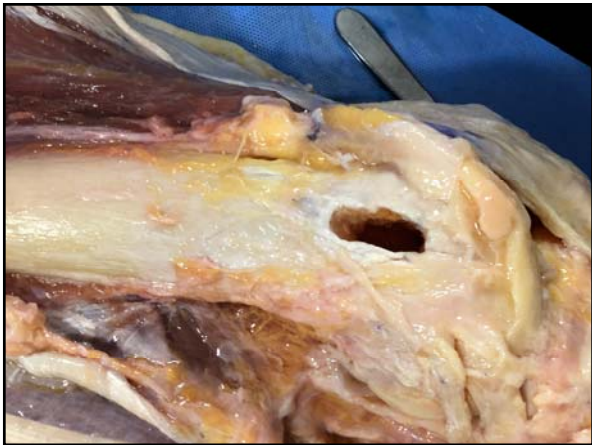

Closure is Standard



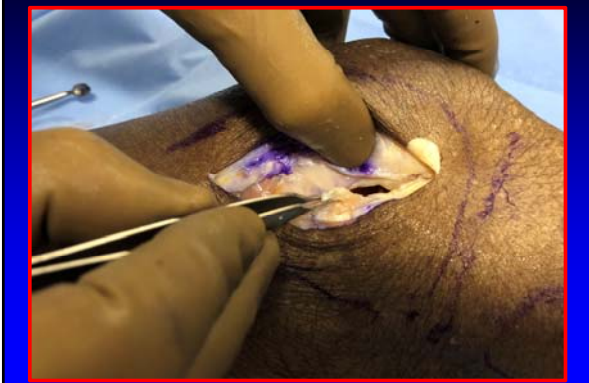

ITB

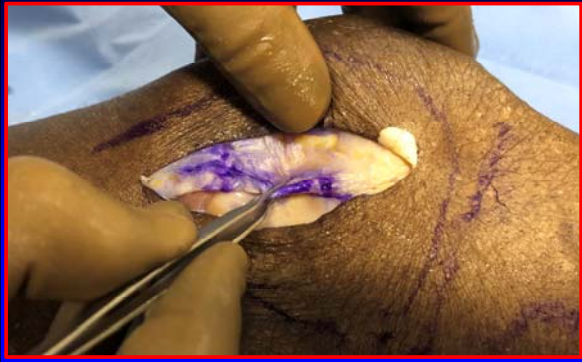

Postop

- NWB for 4 – 6 weeks
- Ipsilateral LE most common purpose
- Typically WB unaffected



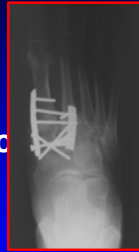

Thank You



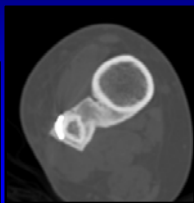

Boston Medical Center
